

Appropriate differential diagnostic considerations include all except:

- Keratoderma
- Callus
- Epidermolytic hyperkeratosis
- Dyshidrotic eczema
- Lichen simplex chronicus

Epidermolytic hyperkeratosis

Notes

- This is an example of an acquired keratoderma
- The histopathology can be similar in many conditions including a callus but not in an epidermolytic hyperkeratosis which would show the classic dissolution of the granular layer

Pronounced hyper and parakeratosis



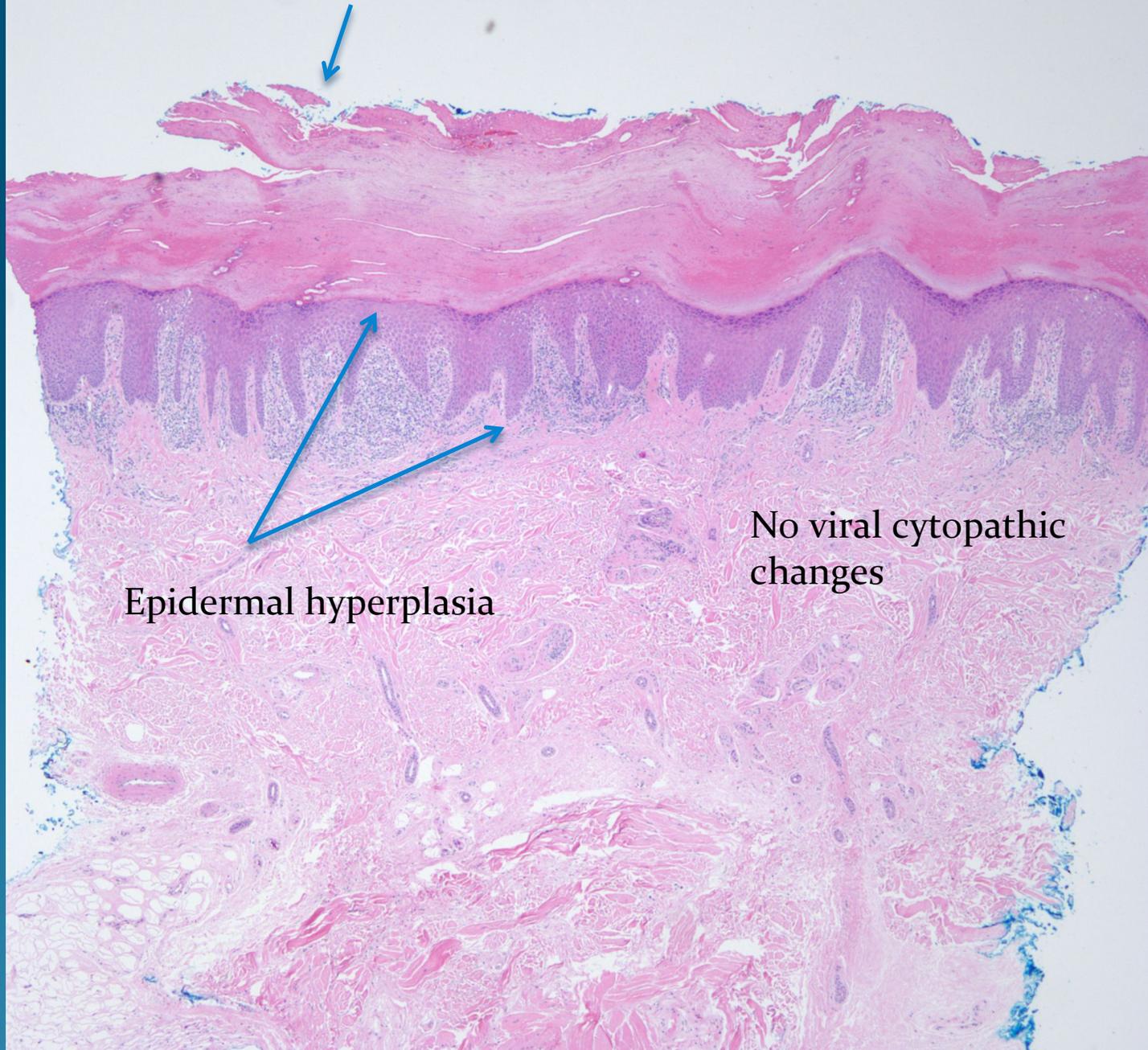

Epidermal hyperplasia

No viral cytopathic changes